Mid brain

Pons

Medulla







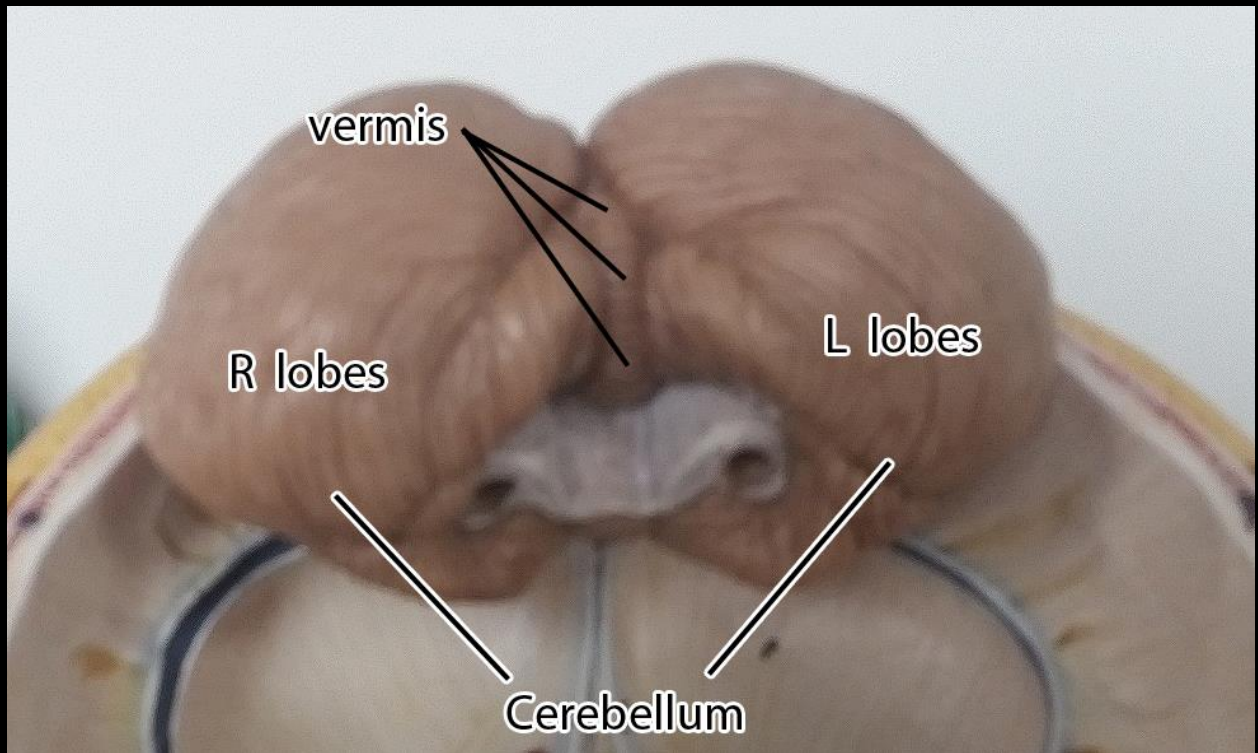

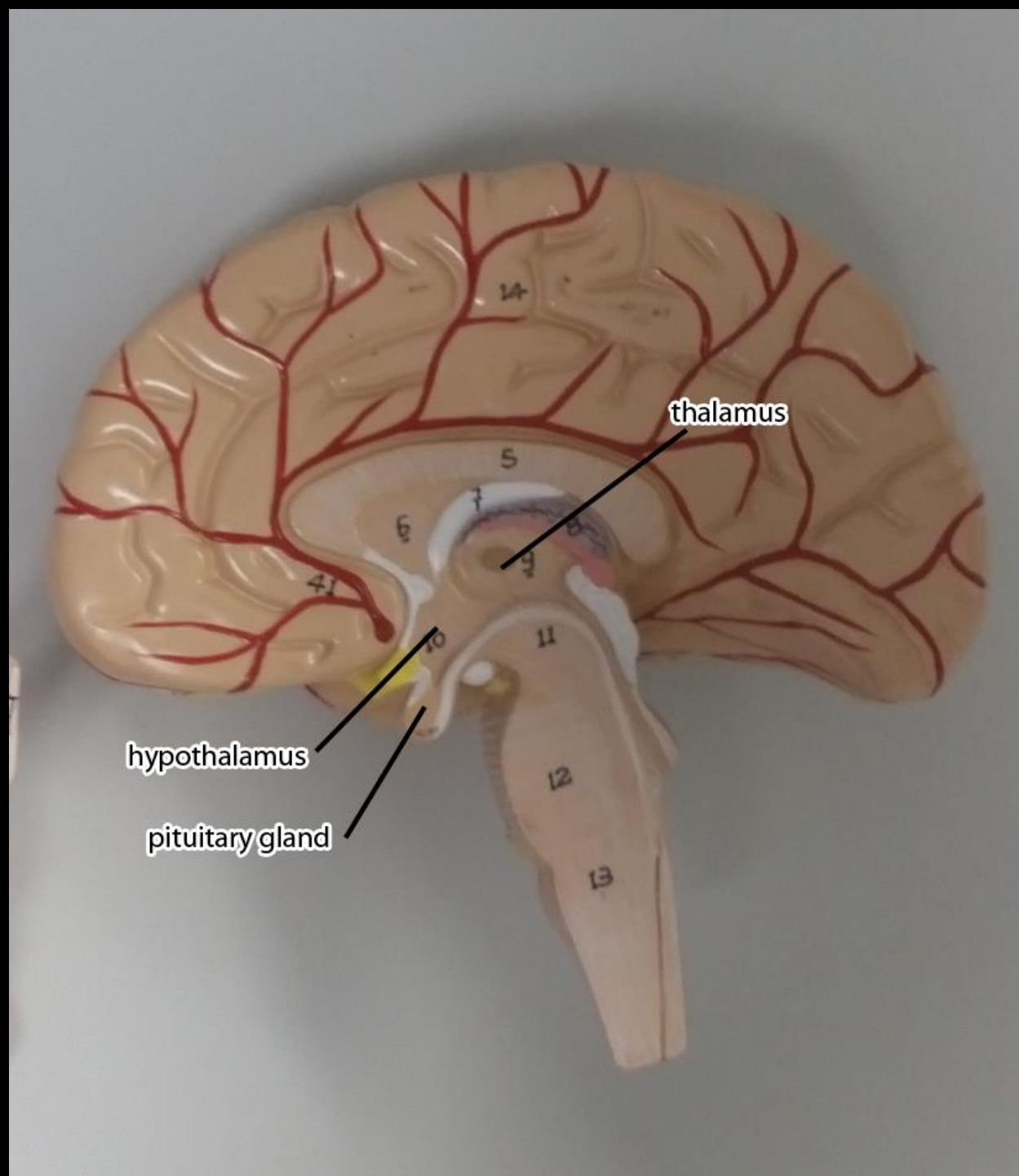

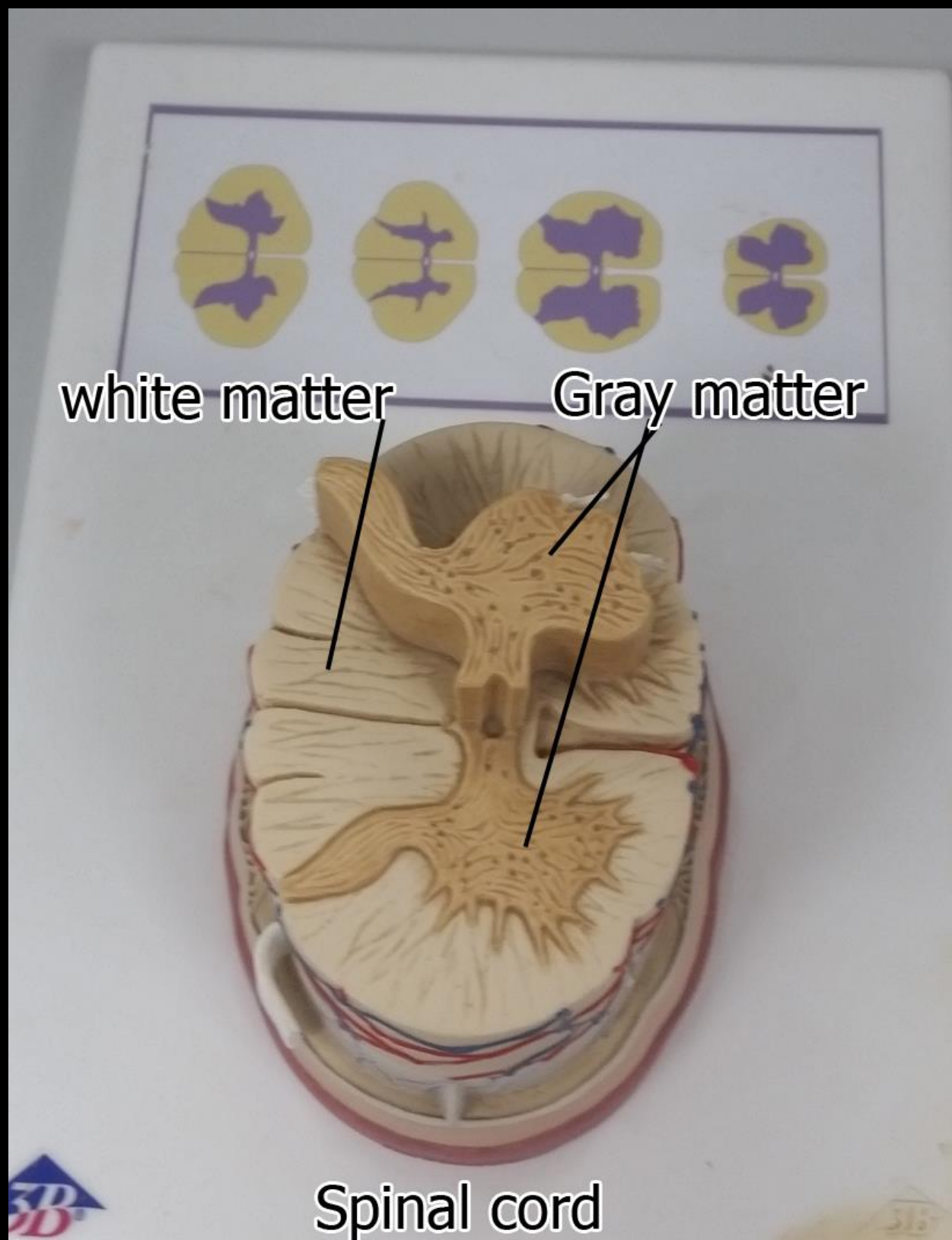

occipital  
lobe

parietal  
lobe

joint

frontal  
lobe











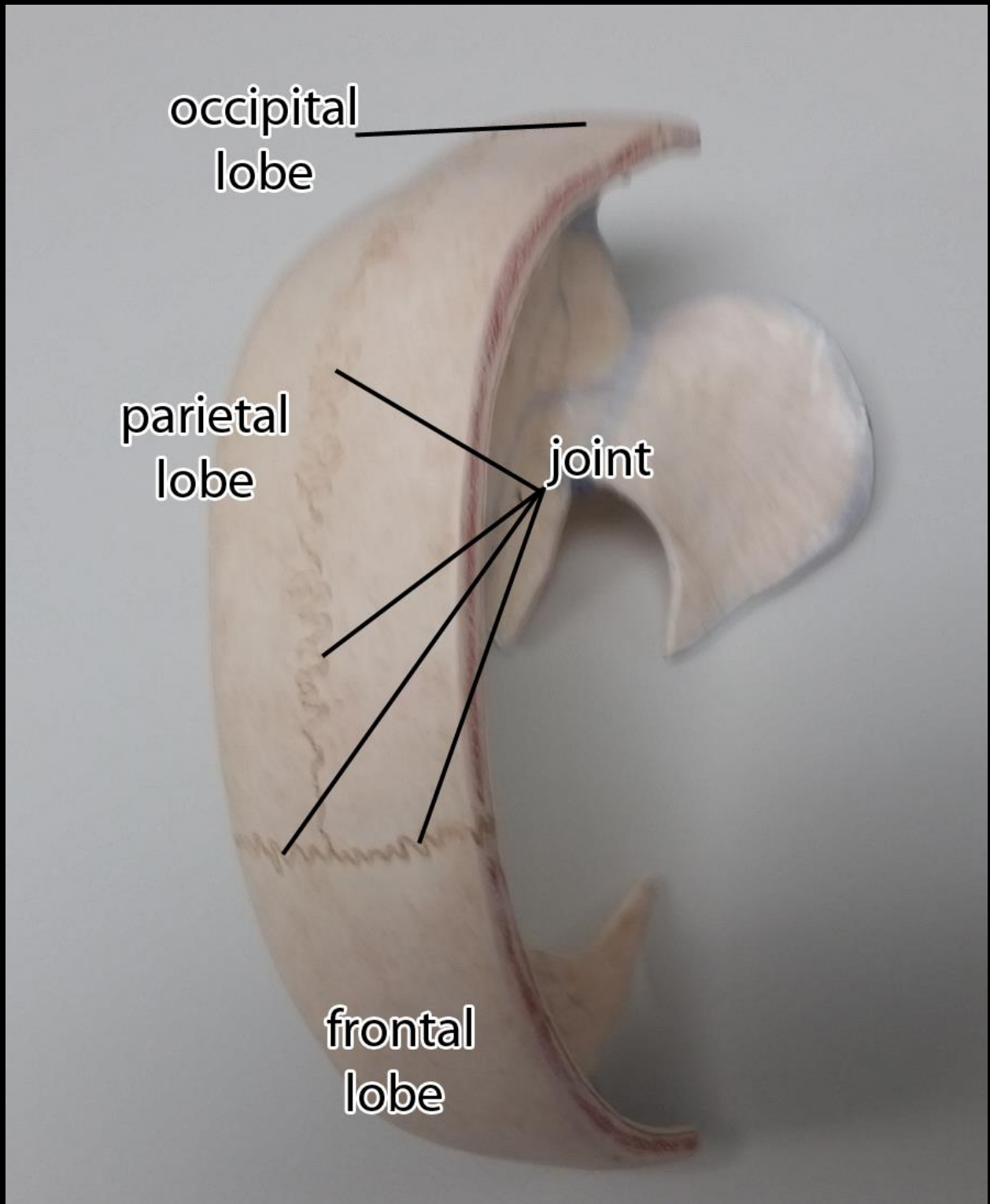

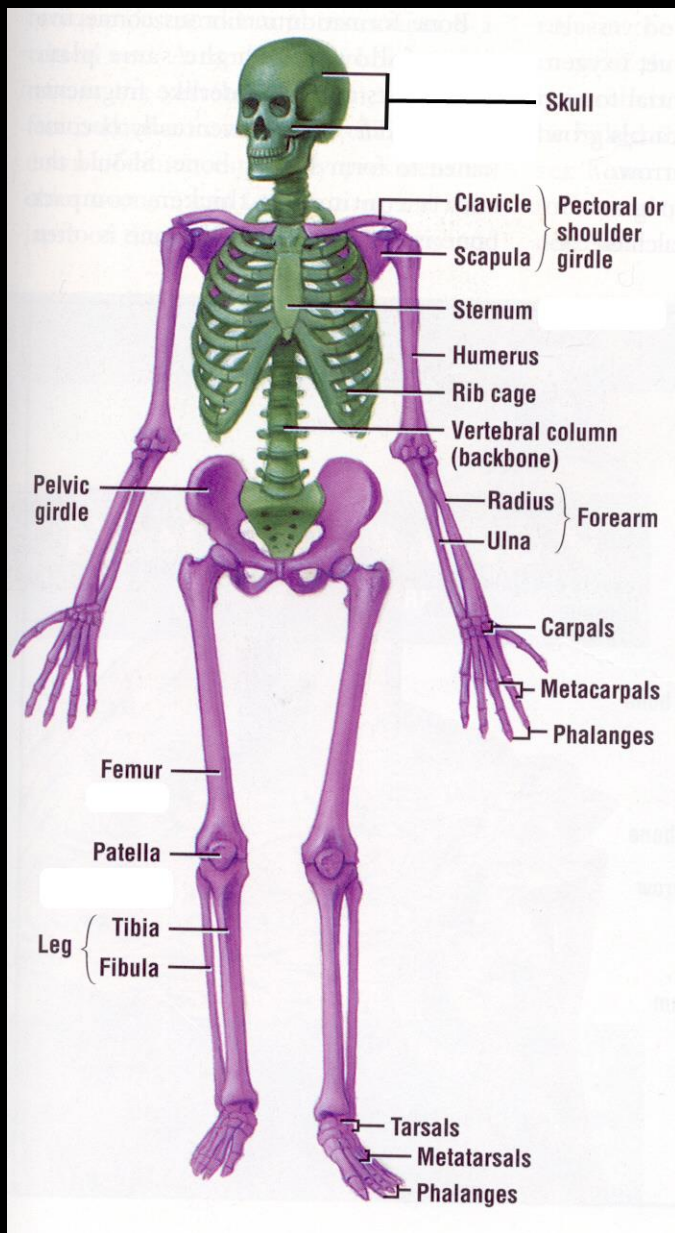

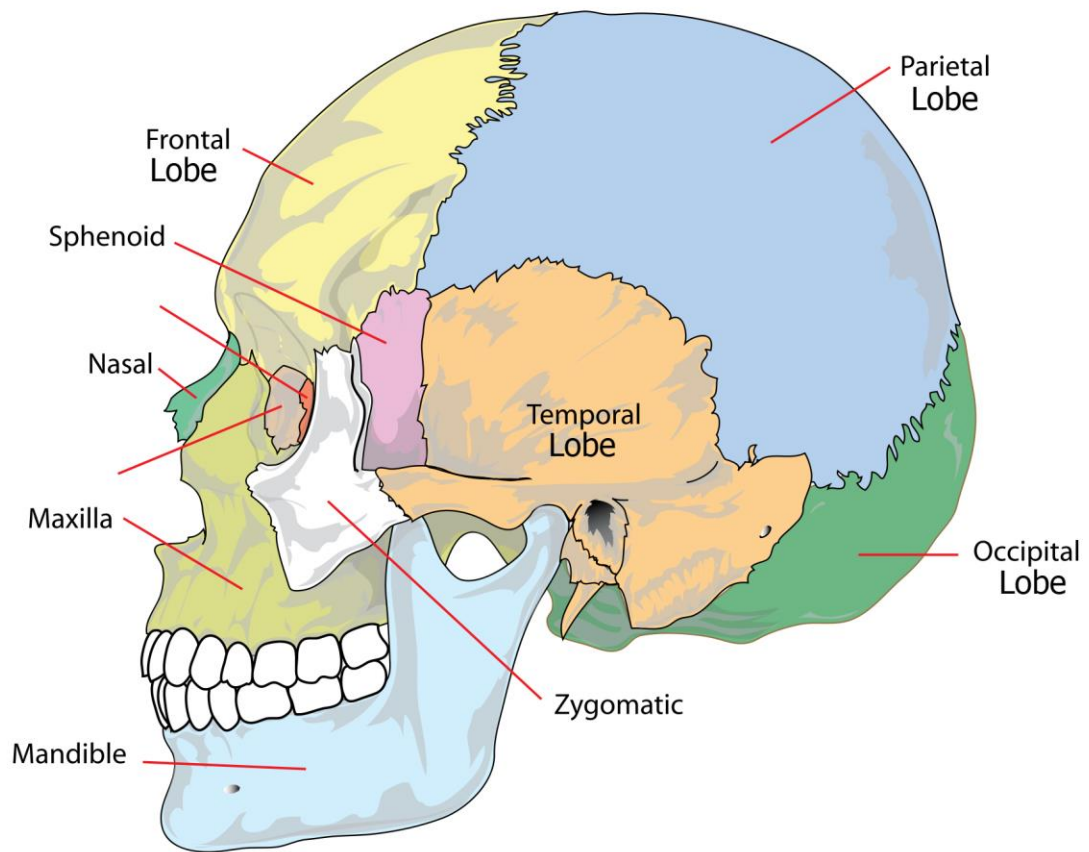

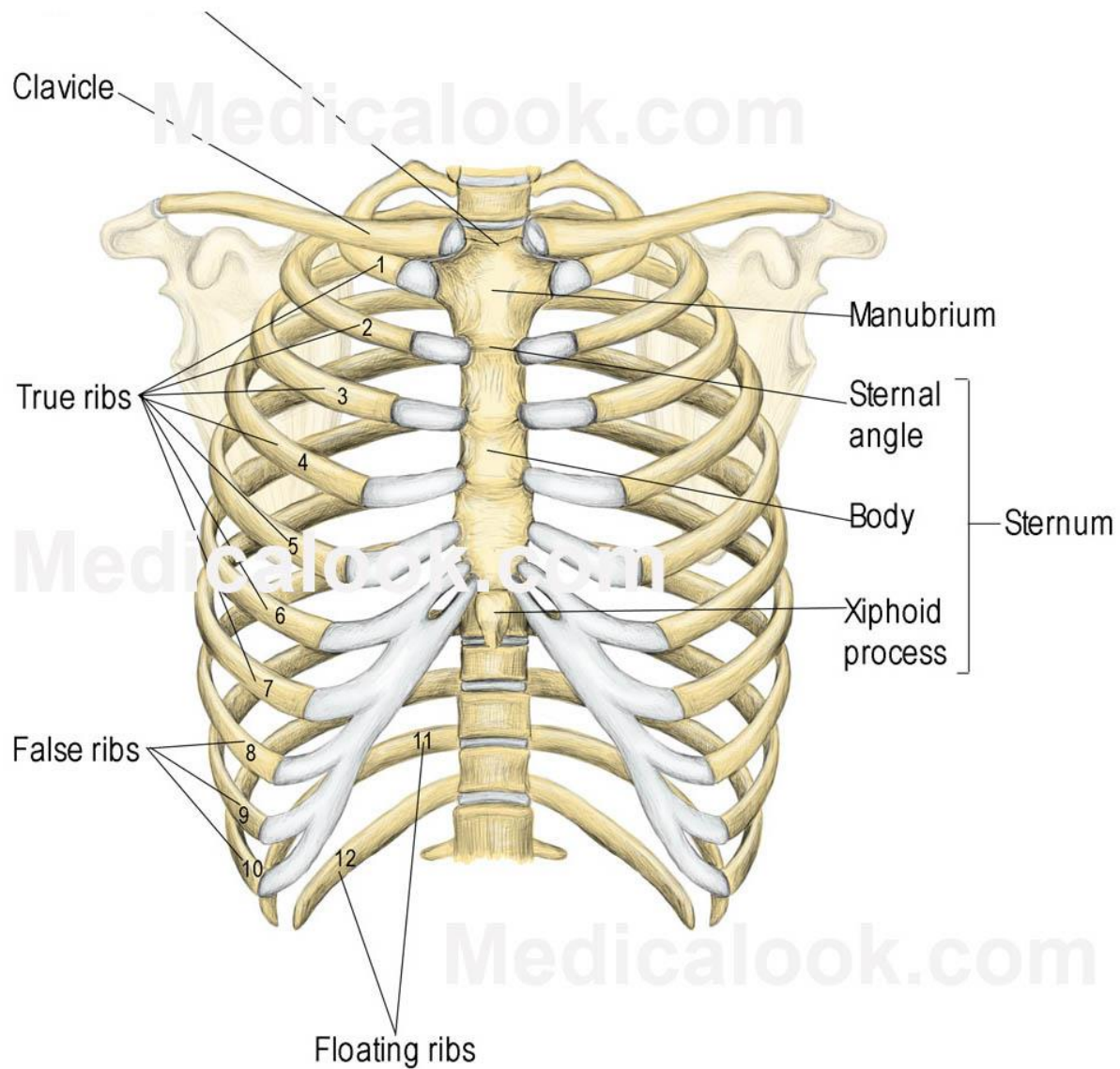

إعداد : جبريل فقيهي

لکم التوفیق والنجاح